



PATIENT

PRESENTING CLINICAL SIGNS

Kona Coty

History: Kona is doing well at home with a good appetite and normal activity level. She does not have any dyspnea nor collapse episodes noted. Kona does not have any current C/S/V/D/PU/PD

SPECIES

HOLTER MONITOR FINDINGS AND RHYTHM ASSESSMENT

Canine

Time analyzed	17:32h
Mean heart rate	69bpm
Maximum heart rate	158bpm
Minimum heart rate	54bpm
VPCs	0
APCs	0

BREED

Doberman

SEX

FS

Interpretation: Underlying normal sinus rhythm with appropriate rate variation. Occasional sinus pauses while sleeping/bradycardic. Max HR is sinus in origin with excitement. No premature beats or dysrhythmias observed.

AGE

3yo

Rhythm diagnosis: Normal sinus rhythm.

WEIGHT

75lbs

RECOMMENDATIONS

Normal recording. No premature beats or extra-nodal tachycardias are noted, and no malignant arrhythmias identified. The HR is appropriate as compared to the diary.

INTERPRETED BY

No medications are indicated at this time. No evidence of arrhythmogenic form of DCM.

Maggie Machen Lamy,
DVM, DACVIM
(Cardiology)

Recheck annually in this predisposed breed, sooner if clinical signs such as syncope arise.

IMAGING PERFORMED BY

IMAGES



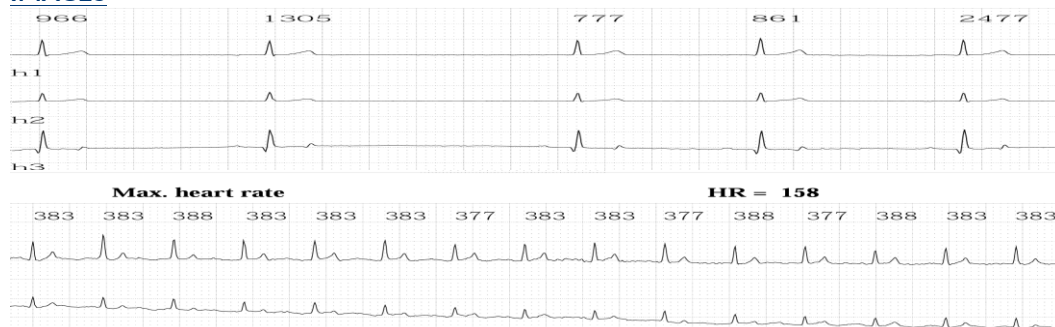

HOSPITAL NAME

Mass Veterinary Services

The information and recommendations provided are based on the images presented by the referring veterinarian. No evaluation can be communicated regarding pathology that was not visible in the image/video clips provided.

REFERRING VET

Dr. Masloski

Thank you for this referral. If the clinical or image interpretation does not parallel your findings or if I can be of any further assistance please contact me.

INVOICE

31777

Maggie Machen Lamy, DVM
Diplomate of the American College of Veterinary Internal Medicine (Cardiology)
info@sonopath.com

DATE

7/11/23